

DOI: https://dx.doi.org/10.51227/ojafr.2024.25

URACHUS ANOMALY IN SHEEP: INCIDENCE AND CONSIDERATIONS PRESENTED IN NEONATAL LAMBS IN THE PERU

Jordan Ninahuanca CARHUAS^{1,3}^{SED}, Michue Salguedo NAPOLEON², Fernando Arauco VILLAR¹, Edgar GARCIA-OLARTE¹, Carlos Quispe EULOGIO³, Yakelin MAURICIO-RAMOS¹, and Ide Unchupaico PAYANO¹

¹Departamento Académico de Zootecnia, Universidad Nacional del Centro del Perú, Av. M.C. 3909, Huancayo, 12000, Perú ²División de Servicio Veterinario, SAIS Pachacútec SAC, CAP, Corpacancha 12780, Marcapomacocha, Perú

³Escuela Profesional de Medicina Veterinaria y Zootecnia, Facultad de Ciencias de la Salud, Universidad Peruana Los Andes, Huancayo, 12002, Perú

^{™⊠}Email: jninahuanca@uncp.edu.pe

Supporting Information

ABSTRACT: Over the years, an anomaly has been observed in newborn lambs, manifesting itself as a curvature in their posture and a slight dampness in the navel, known by the locals as "pupote". For this reason, the present study was carried out to document and present for the first time to the scientific community an anomaly of the urachus in sheep and its incidence. In the sampling process, five lambs who died of starvation were selected. The specimens were transported to the Animal Health Laboratory of the Faculty of Zootechnics of the National University of Central Peru. Radiographic analyses were carried out there. Then the incidence was found in the collected records. The incidence of the anomaly is an average of 0.825±0.09%. This case highlights the persistence of urachus in newborn lambs, evidenced by the identification of a ligament that establishes a connection between the umbilicus and the liver. Specifically, the ligament identified in the described anomalies corresponds to the *ligamentum teres*.



Keywords: Congenital disease, Ligament of the liver, Pupote, Sheep breeding, Urachus.

INTRODUCTION

A Chilean livestock complex stands out as a pre-eminent player in the sheep production sector, housing a considerable population of around 60,000 sheep (Valenzuela et al., 2019; Carhuas et al., 2022). Its role in Peruvian livestock farming is of significant economic relevance. It originated as a cooperative of surrounding communities, and later consolidated under the Agrarian Reform Law, as an Agrarian Society of Social Interest (SAIS) (Hurtado, 2020). Given the considerable magnitude of sheep production in this entity, several diseases and rare cases have been recorded that deserve attention from the scientific community.

The characterization of the patent urachus is established by the permanence of the tubular connection between the urinary bladder and the umbilicus after the delivery process, as has been noted by previous studies (Buddha et al., 2019; Wilson et al., 2019; Shi et al., 2022). Throughout the gestational period, this phenomenon plays a crucial role in facilitating the drainage of the bladder into the allantoic sac, as documented by Perondi et al. (2020). This process proves to be an essential component in the understanding of fetal physiology, establishing a structural connection that persists beyond birth and thus contributes to physiological dynamics during prenatal and postnatal development.

After birth and subsequent rupture of the umbilical cord, the urachus is expected to close, allowing urine to pass through the urethra (Steiner and Lejeune, 2009). In situations of patent urachus, a constant dribbling of urine from the umbilical stump is evident (Naiem et al., 2022). The process of involution of the umbilical arteries, which connect the internal iliac arteries to the placenta, results in their transformation into the round ligaments of the bladder (Sarmiento et al., 2021). For its part, the umbilical vein, establishing the connection between the placenta, the liver, and the porta cava, regresses to become the round ligament of the liver within the falciform ligament (Mottet et al., 2017).

This anatomical phenomenon, on which the present review is based, highlights the importance of the urachus in the perinatal context and its anatomophysiological repercussions according to the current scientific literature.

CASE PRESENTATION

The study was carried out in the company "SAIS Pachacútec S.A.C", in the facilities of the Production Unit: Corpacancha (11021'46" S; 76013'11" W), located in the district of Marcapomacocha, Province of Yauli, Junín Region - Peru (Figure

1). In Peru, especially in large livestock companies such as SAIS, lambing usually begins in November. This company belongs to the livestock sector, producing more than 60,000 sheep of the Corriedale breed (Carhuas et al., 2023), 17,000 alpacas, and 4,000 cattle.

During the sampling process, five lambs that had died of starvation and exhibited the anomaly were selected. All of them had similar weights, belonged to the Corriedale breed, and were offspring of ewes from the cattle section, with a dental age of "4D." All lambs were disinfected with iodine at birth and their first lactation was ensured by the "huateros" (field personnel in charge of ensuring the first lactation of the rejected lambs). To evaluate the incidence, lambing records were collected for the 2023 lambing season from the Corpacancha, Santa Ana, and Conocancha production units.

We proceeded to identify lambs with peculiarities in their birth and physiology, manifesting themselves as hunched neonates (Figure 2a), without evidence of fever and with a slight dampness in the umbilicus. Subsequently, the deceased lambs identified with the aforementioned peculiarities underwent an autopsy (Figure 2b) which confirmed the reason for their death, known since the 1980s by the workers as "pupote". This term refers to lambs that, on post-mortem examination, showed a ligament connecting the liver to the umbilicus, characterized by a hunched posture and listless behavior. After that, the specimens were kept in a refrigerated thermal box for transport to the Animal Health Laboratory of the Faculty of Animal Science of the Universidad Nacional del Centro del Perú. In this phase, radiographic analyses were carried out with the El Detector Careray equipment (Figure 2c), using analog radiography to obtain images that facilitated the detailed description of the pathology.

Finally, a thorough autopsy was performed, during which tissues, veins, ligaments, and organs were identified and examined. This was done with the support of the research group to ensure proper identification and description of the anomaly.

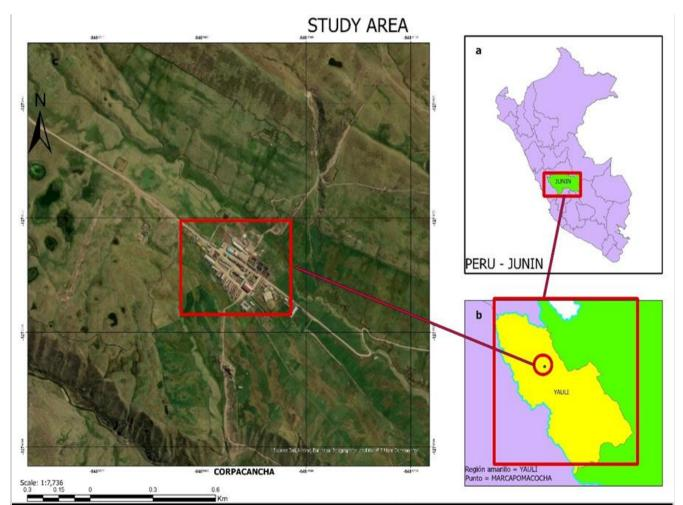

Figure 1 - Location of the study; a. map of Peru by region (green color, shows the Junín region); b. map of the Junin region (yellow color, shows the province of Yauli). District of Marcapomacocha; c. Satellite image, shows the study site, which belongs to the SAIS "PACHACUTEC" SAC - U.P. Corpacancha.

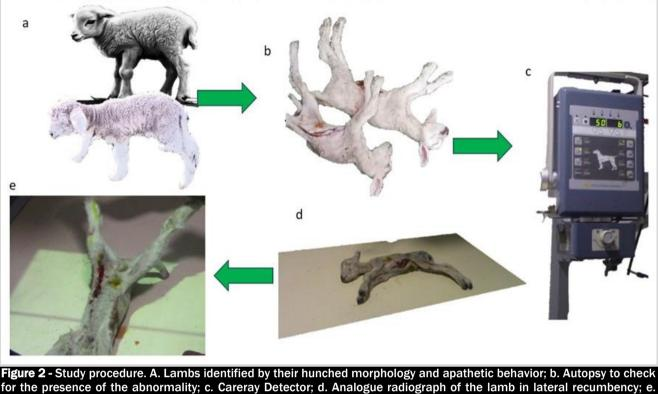

Analogue radiograph of the lamb in dorsal decubitus.

DISCUSSION

The incidence of the anomaly averages 0.825 ± 0.09 % (Table 1) show similarities with the findings reported in Canada, where incidental incidences of urachal anomalies were recorded in a pediatric center caring for newborns (Gleason et al., 2015). There is also agreement with previous studies addressing this issue in infants, such as the work of Chiarenza et al. (2009). Similarly, our results are consistent with those of Dhillon et al. (2015), who claim that urachal abnormalities do not exceed 1% of the population. A comprehensive review of the literature evidences, through parenthetical citations, consistency in the paucity of reported cases of persistent urachus (Hirose et al., 2017; Rojas-Quintero et al., 2023;), underscoring the infrequency of this condition. Diagnostics and some treatment approaches, such as surgical incisions via laparoscopy and cauterizations (Sarmiento et al., 2021), appear to be the best options. These results highlight the importance of undertaking comprehensive longitudinal studies in the future, as indicated by Wilson et al. (2019).

The results obtained from the analog radiographs revealed the presence of the anomaly, commonly referred to by villagers as "pupote", in the lambs submitted for analysis and positioned in dorsal recumbency (Figure 3a,b). In contrast, an X-ray of a lamb without the above-mentioned anomaly, which was in the lateral decubitus position, was included. For ease of comparison, Figure 4 illustrates both a lamb with the presence of the anomaly (Figure 4a) and a lamb with uncomplicated natal development (Figure 4b).

The clinical manifestations identified corroborated the diagnosis of persistent urachus. In the analysis, the presence of transitional epithelium in the inner layer was evident (Figure 5a), corresponding to the same type of epithelium characteristic of the tunica interna of the urinary bladder, as established by Bacha and Bacha (2001), Zamora (2006), and Del Cid et al. (2023). Persistence of the urachus, which results in the non-complete obliteration of this structure after birth, may be due to various causes (abnormal development, genetic, urachal regression problems, and environmental factors; Cappele et al., 2001; Gelikman et al., 2023). It is important to note that persistent urachus can vary in severity and presentation, and is not always associated with significant health problems. However, in some cases, it may predispose to urinary tract infections or other urinary tract complications (Kim et al., 2021). Moreover, to explain the detected anomaly, the configuration of the systemic venous system has been the subject of analysis by several scholars (CFW, 1925; Beaubien-Souligny et al., 2020; Ziętek, 2022), who have sought to understand the anomaly present in the connection between the umbilicus and the liver. One possible explanation for the formation of this anomaly is visualized in Figure 4a. It is postulated that, during the early stages of embryonic development, the venous system is characterized by the persistence of the left vitelline venous connection to the liver (Azuma et al., 2002). Later, the left vitelline vein disappears, and blood from the placenta is redirected to the right sinus horn (Hikspoors et al., 2017; Terasaki et al., 2020), apparently giving rise to the presence of the round ligament of the liver (*ligamentum teres*).

Terasaki et al. (2020) mentioned that surgeons should be aware of portal and hepatic vein anomalies in patients with alterations in the *ligamentum teres*, as this could carry significant risks. Persistent urachus in sheep is a rare phenomenon that has been identified as an exceptional anatomical case. The urachus, a tubular structure that connects the urinary bladder to the umbilicus during fetal development, normally closes after birth, forming the umbilical ligament (Ziętek, 2022). However, this case report highlights an unusual variation in which a persistent ligament connecting the umbilicus to the liver is observed in newborn lambs identified as *ligamentum teres*, which, from the literature reviewed, lambs with persistence of the urachus have this persistence of the *ligamentum teres* (Figure 5b). Clarifying the terminology used by the field shepherds of "Pupote".

Table 1 - The incidence of the anomaly averages

Lambs born (n)	Lambs with the presence of the anomaly (n)	Incidence
10501	98	0.933
3502	26	0.742
3004	24	0.799
	10501 3502	the anomaly (h) 10501 98 3502 26

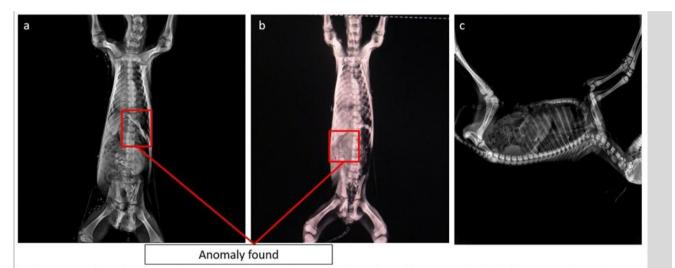

Figure 3 - Analogue radiographs of three lambs. a. Analogue radiograph of lamb in dorsal recumbency (lamb with abnormality); b. Analogue radiograph of lamb in dorsal recumbency (lamb with abnormality); c. Analogue radiograph of lamb in lateral decubitus (lamb without abnormality).

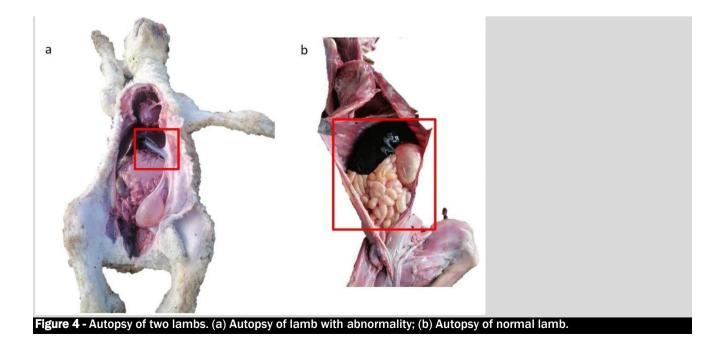

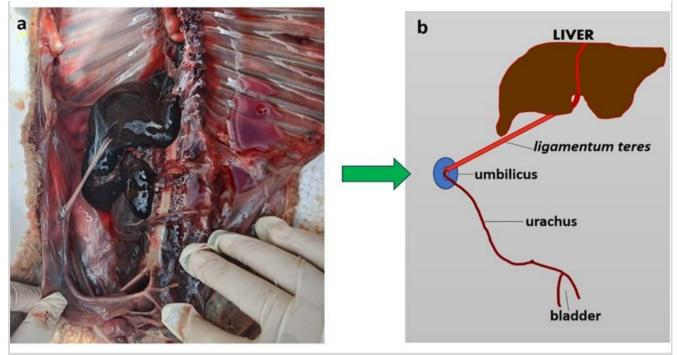

Figure 5 - Identification of the abnormality. a. Lamb with persistent urachus, ligamentum teres present; b. Identifying the components observed in the Lamb.

CONCLUSION

This "pupote" case highlights the persistence of urachus in newborn lambs, evidenced by the identification of a ligament that establishes a connection between the umbilicus and the liver. Specifically, the ligament identified in the described anomalies corresponds to the *ligamentum teres*. The incidence of persistent urachus, represented by persistent *ligamentum teres*, in neonatal lambs is 0.82%. This condition is classified as a congenital disease, possibly influenced by several factors, including abnormal development, genetic factors, problems in urachal regression, and environmental variables.

DECLARATIONS

Corresponding author

Correspondence and requests for materials should be addressed to Jordan Ninahuanca Carhuas. E-mail: jninahuanca@uncp.edu.pe; ORCID: https://orcid.org/0000-0002-0137-0631

Ethical regulations

The present research is subject to the rules and ethical codes of Peruvian Law No. 30407, article 19, which establishes the animal welfare protocols and the conditions under which specimens should be included for academic-scientific purposes only. In addition to having the approval by the ethical charter of animal welfare LETTER N° 003-GRJ-DRA-AAC-PERÚ-2023.

Authors' contribution

J.N. Carhuas: conceptualization, research, writing-revision and editing. N.M. Salguedo: conceptualization, sampling and research. F.A. Villar: writing the original draft, visualization, and revision. E. García-Olarte: visualization, formal analysis, writing, revision and editing. C.Q. Eulogio: visualization, formal analysis, and conceptualization. Yakelin Mauricio Ramos: methodology, photo editing, and revision. I.U. Payano: Redaction.

Acknowledgements

The authors would like to thank the staff of the U.P. Corpacancha, especially Don Lucas Aliaga and Ángel Artica Capcha, for their collaboration at all times. We would also like to thank the workers of the U.P. Santa Ana for their hospitality throughout the research process.

Consent to publish

All authors agree to the publication of this manuscript.

Competing Interests

The authors have not declared any competing interest.

REFERENCES

- Azuma C, Tohno Y, Tohno S, Moriwake Y, Utsumi M and Yamada M (2002). Persistent left hepatic venous connection with the right atrium and the ductus venosus. Anatomical science international, 77: 124-127 doi: https://doi.org/10.1046/j.0022-7722.2002.00001.x
- Bacha WJ and Bacha LM (2001). Color atlas of veterinary histology: Inter-Médica, from https://apunteca.usal.edu.ar/id/eprint/3000/
- Beaubien-Souligny W, Rola P, Haycock K, Bouchard J, Lamarche Y, Spiegel R and et al. (2020). Quantifying systemic congestion with pointof-care ultrasound: development of the venous excess ultrasound grading system. The ultrasound journal, 12: 1-12. doi: https://doi.org/10.1186/s13089-020-00163-w
- Buddha S, Menias CO and Katabathina VS (2019). Imaging of urachal anomalies. Abdominal Radiology, 44: 3978-3989. doi: https://doi.org/10.1007/s00261-019-02205-x
- Cappele O, Sibert L, Descargues J, Delmas V and Grise P (2001). A study of the anatomic features of the duct of the urachus. Surgical and Radiologic Anatomy, 23: 229-235. doi: <u>https://doi.org/10.1007/s00276-001-0229-1</u>
- Carhuas JN, Dionisio CC, Napoleón MS, Augusto SP and Marcial BH (2022). Efficiency of the technique "chumir" on labor time and personnel required for sheep dosing. Voz Zootecnista, 2(1): 20-25. https://revistas.uncp.edu.pe/index.php/vozzootecnista/article/view/1826
- Carhuas JN, Paco JLC, Martínez FG, Gomez EA, Camargo AC, Aquino VS and et al. (2023). Inclusion of whey in the diet of fattening rams. Revista de Investigaciones Veterinarias del Perú, 34(6): e25132-e25132. doi: <u>https://doi.org/10.15381/rivep.v34i6.25132</u>
- CFW M (1925). The development of the inferior vena cava in man. Animal Journal Anatomic, 35: 331-383. doi: <u>https://doi.org/10.1002/aja.1000350302</u>
- Chiarenza SF, Scarpa MG, D'Agostino S, Fabbro MA, Novek SJ and Musi L (2009). Laparoscopic excision of urachal cyst in pediatric age: report of three cases and review of the literature. Journal of Laparoendoscopic & Advanced Surgical Techniques, 19(S1): s183-s186. doi: https://doi.org/10.1089/lap.2008.0184.supp
- Del Cid VAL, Vargas ÁDV and Herrera MAO (2023). Adenocarcinoma and Urachal Lithiasis, Review of the Literature and Report of a Case. Revista Guatemalteca de Urología, 11(1): 17-21. doi: https://doi.org/10.54212/27068048.v11i1.144
- Dhillon J, Liang Y, Kamat AM, Siefker-Radtke A, Dinney CP, Czerniak B and et al. (2015). Urachal carcinoma: a pathologic and clinical study of 46 cases. Human pathology, 46(12): 1808-1814. doi: https://doi.org/10.1016/j.humpath.2015.07.021
- Gelikman DG, Ibanez KR, Ghattas YS, Craver EC, Casas-Melley AT, Ellsworth P and et al. (2023). Management of urachal anomalies in pediatric patients: A comparison of treatment strategies between pediatric urology and general surgery. Journal of Pediatric Urology, 20(1):75-e1. doi: https://doi.org/10.1016/j.jpurol.2023.09.013
- Gleason JM, Bowlin PR, Bagli DJ, Lorenzo AJ, Hassouna T, Koyle MA and et al. (2015). A comprehensive review of pediatric urachal anomalies and predictive analysis for adult urachal adenocarcinoma. The Journal of Urology 193(2): 632-636. doi: <u>https://doi.org/10.1016/j.juro.2014.09.004</u>
- Hikspoors JP, Peeters MM, Mekonen HK, Kruepunga N, Mommen GM, Cornillie P, and et al. (2017). The fate of the vitelline and umbilical veins during the development of the human liver. Journal of anatomy, 231(5): 718-735. doi: <u>https://doi.org/10.1111/joa.12671</u>
- Hirose Y, Shikino K and Ikusaka M (2017). An abscess of urachal remnant. Journal of General Internal Medicine, 32: 360-360. doi: https://doi.org/10.1007/s11606-016-3804-1
- Hurtado AD (2020). The agrarian reform and communal processes: the communities of the Cahuide and Túpac Amaru SAIS in Peru's central highlands. Revista del Instituto Riva-Agüero, 5(2): 299-337. doi: <u>https://doi.org/10.18800/revistaira.202002.010</u>
- Kim DS, Vaquer S, Mazzolai L, Roberts LN, Pavela J, Watanabe M, and et al. (2021). The effect of microgravity on the human venous system and blood coagulation: a systematic review. Experimental Physiology, 106(5): 1149-1158. doi: <u>https://doi.org/10.1113/EP089409</u>
- Mottet N, Chaussy Y, Arbez-Gindre F and Riethmuller D (2017). Physiology and pathologies of the umbilical cord. EMC-Ginecología-Obstetricia, 53(4): 1-12. doi: <u>https://doi.org/10.1016/s1283-081x(17)86887-9</u>
- Naiem MEA, Mohammed NIM and Mohammed R (2022). Infected urachal sinus with de novo stone and peritonism in a young athlete adult: A case report. International Journal of Surgery Case Reports, 101: 107784. doi: <u>https://doi.org/10.1016/j.ijscr.2022.107784</u>.
- Perondi F, Puccinelli C, Lippi I, Della Santa D, Benvenuti M, Mannucci T and et al. (2020). Ultrasonographic diagnosis of urachal anomalies in cats and dogs: retrospective study of 98 cases (2009–2019). Veterinary Sciences, 7(3): 84. doi: https://doi.org/10.3390/VETSCI7030084
- Rojas-Quintero K, Collazos-Malagón M, Velásquez JC and Merchán-Galvis A (2023). Persistence of urachus in a young patient. Case report. Revista Colombiana de Cirugía, 38(3): 549-555. doi: <u>https://doi.org/10.30944/20117582.2193</u>
- Sarmiento RH, Marroquín A, Cárdenas CAC and Cardona AMF (2021). Omphalitis and umbilical cord cyst associated with patent urachus in a newborn. Pediatría, 54(2): 78-81. doi: <u>https://doi.org/10.14295/rp.v54i2.152</u>
- Shi Z-Y, Hou S-L and Li X-W (2022). Silver dressing in the management of an infant's urachal anomaly infected with methicillin-resistant Staphylococcus aureus: A case report. World Journal of Clinical Cases, 10(8): 2629. doi: <u>https://doi.org/10.12998/wjcc.v10.i8.2629</u>
- Steiner A and Lejeune B (2009). Ultrasonographic assessment of umbilical disorders. Veterinary Clinics: Food Animal Practice, 25(3): 781-794. doi: https://doi.org/10.1016/j.cvfa.2009.07.012

- Terasaki F, Yamamoto Y, Sugiura T, Okamura Y, Ito T, Ashida R, an et al. (2020). A case of perihilar cholangiocarcinoma with bilateral ligamentum teres hepatis treated with hepatopancreatoduodenectomy. Surgical Case Reports, 6: 1-4. doi: https://doi.org/10.1186/s40792-020-0793-4
- Valenzuela H, Vaquerizo M and Ramírez I (2019). Influence of the activity of the Andean fox (Pseudalopes Culpaeus) on sheep breeding in a livestock enterprise in central Peru. Ciencia y Desarrollo, 21(1): 15-22. doi: https://doi.org/10.21503/cyd.v21i1.1717

Wilson AL, Gandhi J, Seyam O, Rahmani B, Patel S, Joshi G, and et al. (2019). Urachal anomalies: a review of pathological conditions, diagnosis, and management. Translational Research in Anatomy, 16: 100041. doi: <u>https://doi.org/10.1016/j.tria.2019.100041</u>

Zamora GE (2006). Urachus: Developmental anomalies, anatomical features and presentation of two cases. Revista chilena de radiología, 12(1): 9-11. doi: https://doi.org/10.4067/s0717-93082006000100004

Ziętek Z (2022). Unusual variability of the superficial venous system of the upper limb and its consequences for deep venous system. Folia Morphologica, 81(1): 254-257. doi: <u>https://doi.org/10.5603/FM.A2020.0147</u>

Publisher's note: Scienceline Publication Ltd. remains neutral with regard to jurisdictional claims in published maps and institutional affiliations.

Open Access: This article is licensed under a Creative Commons Attribution 4.0 International License, which permits use, sharing, adaptation, distribution and reproduction in any medium or format, as long as you give appropriate credit to the original author(s) and the source, provide a link to the Creative Commons licence, and indicate if changes were made. The images or other third party material in this article are included in the article's Creative Commons licence, unless indicated otherwise in a credit line to the material. If material is not included in the article's Creative Commons licence and your intended use is not permitted by statutory regulation or exceeds the permitted use, you will need to obtain permission directly from the copyright holder. To view a copy of this licence, visit https://creativecommons.org/licenses/by/4.0/.

© The Author(s) 2024